

Color the Blood Vessels



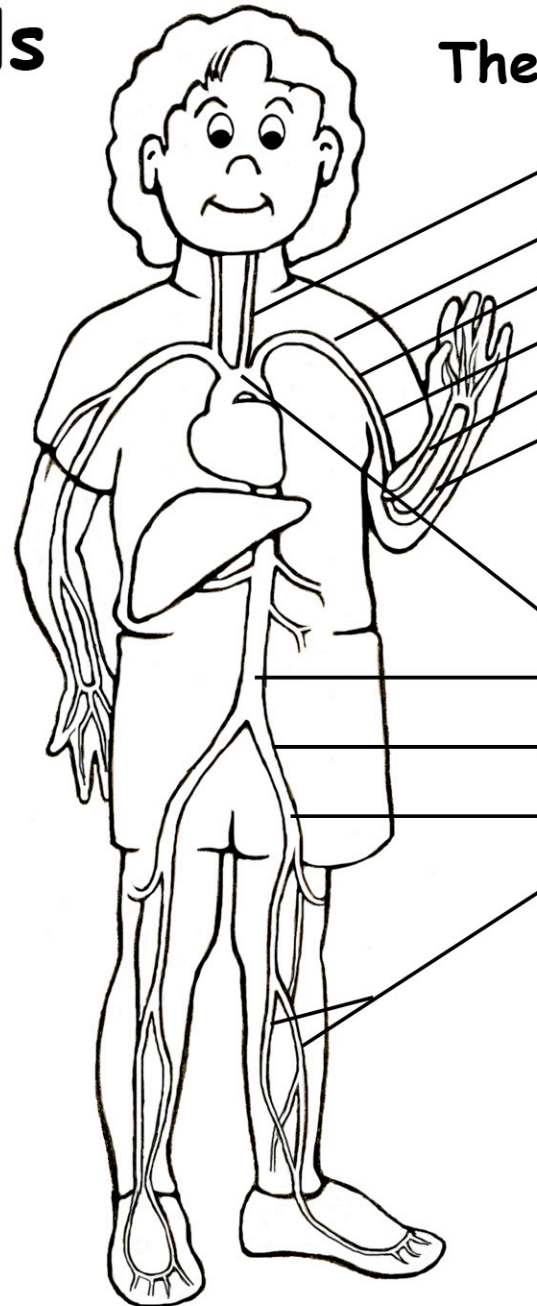

The Arteries

carotid artery (to head)

subclavian artery (in shoulder) becomes axillary (in armpit) which becomes brachial artery (in upper arm) then splits into radial artery (to outside of arm) and ulnar artery (to inside of arm)

arch of the aorta becomes

abdominal aorta (to organs) then splits to iliac arteries (to pelvic region) and become femoral artery (to legs) then splits into tibial arteries (to legs and feet)